Cas 3

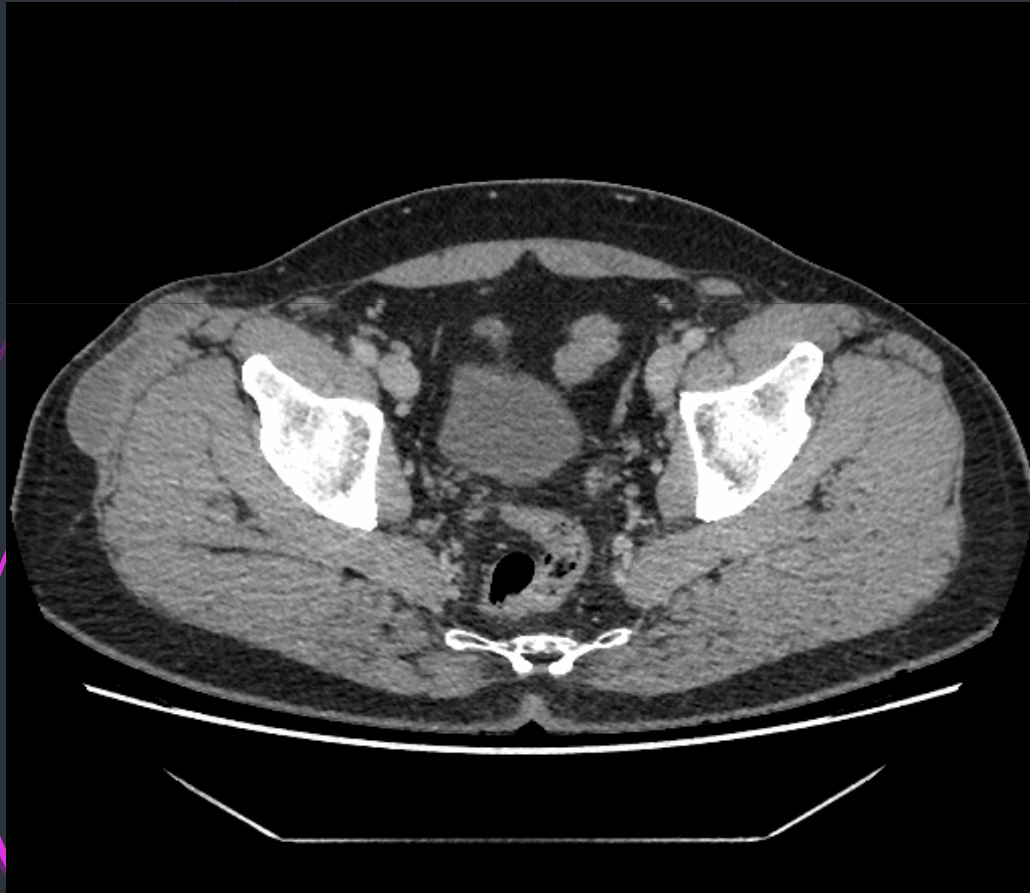

Homme de 60 ans,

Douleur et tuméfaction inguinales droites
post chute de ski il y a 2 ans.



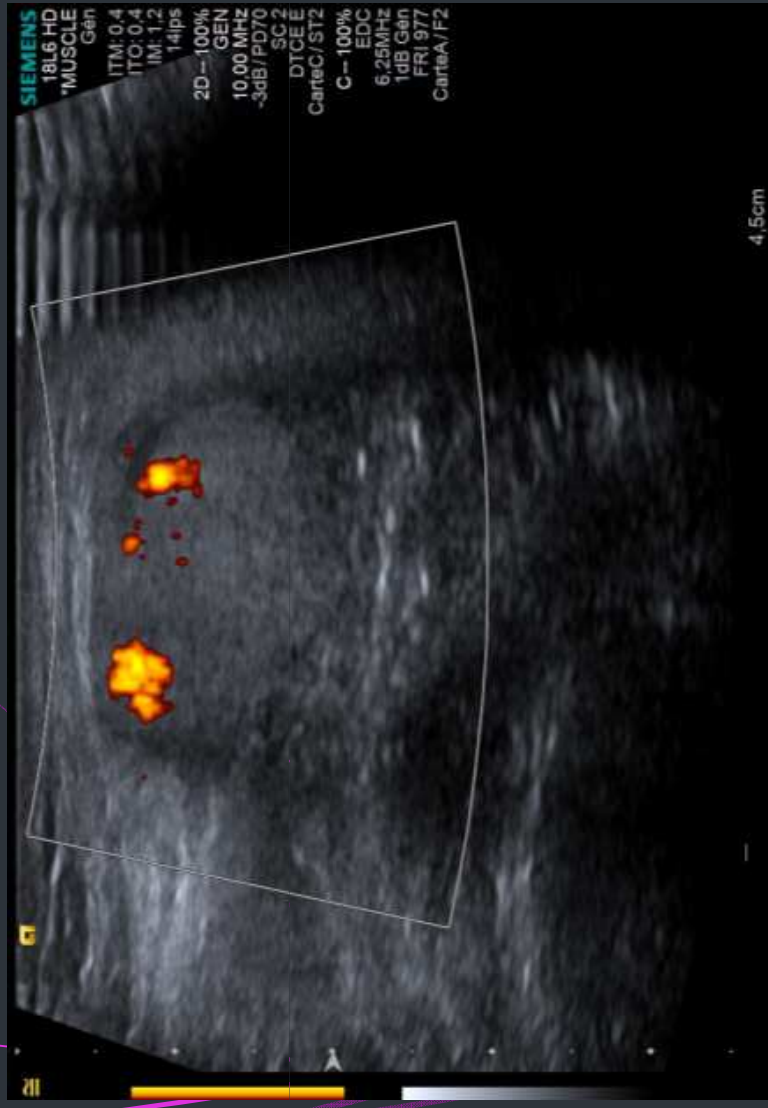

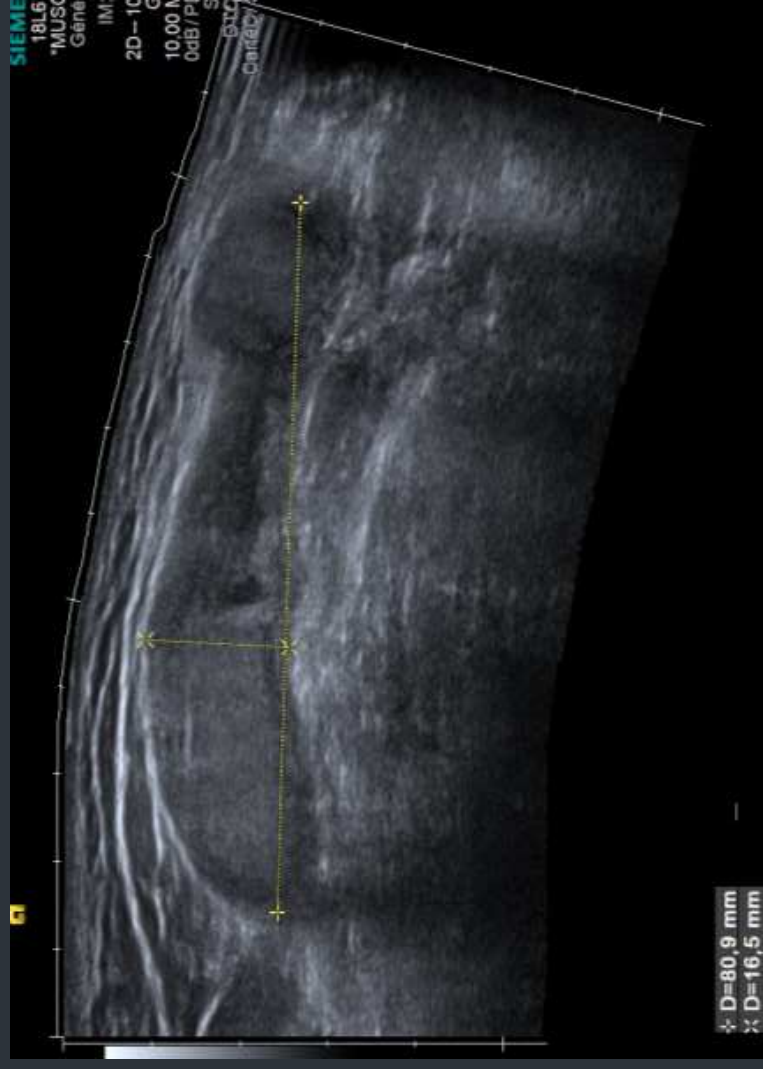

T2 étoile



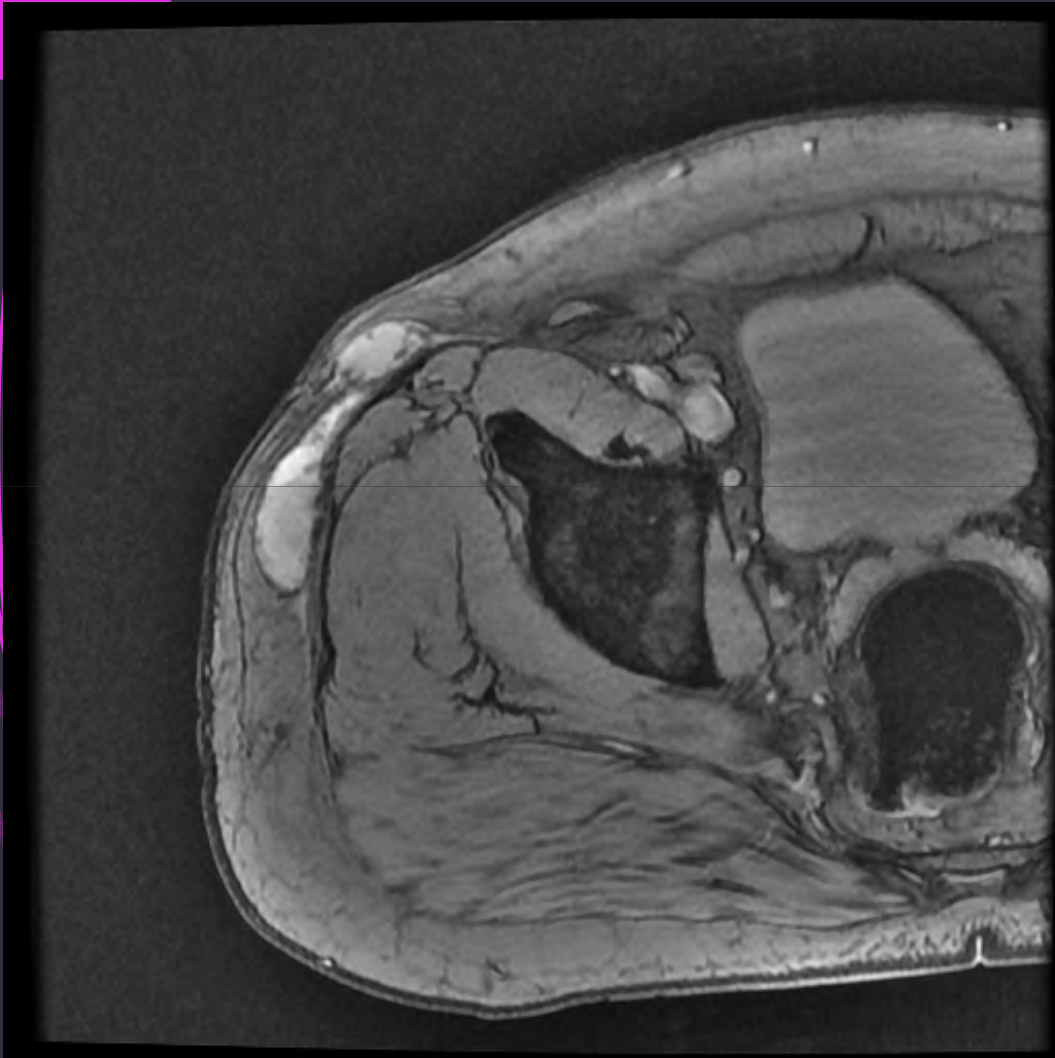

FS

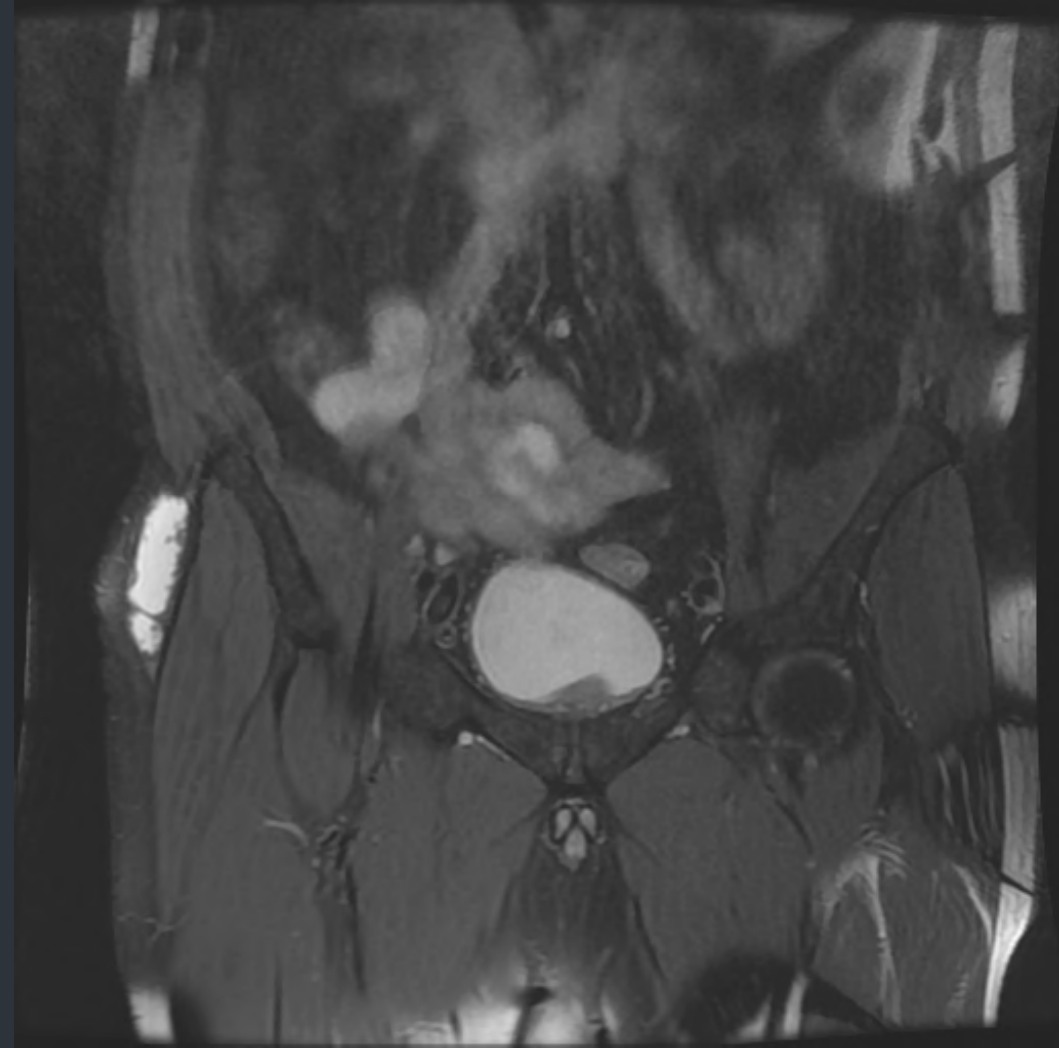

gado



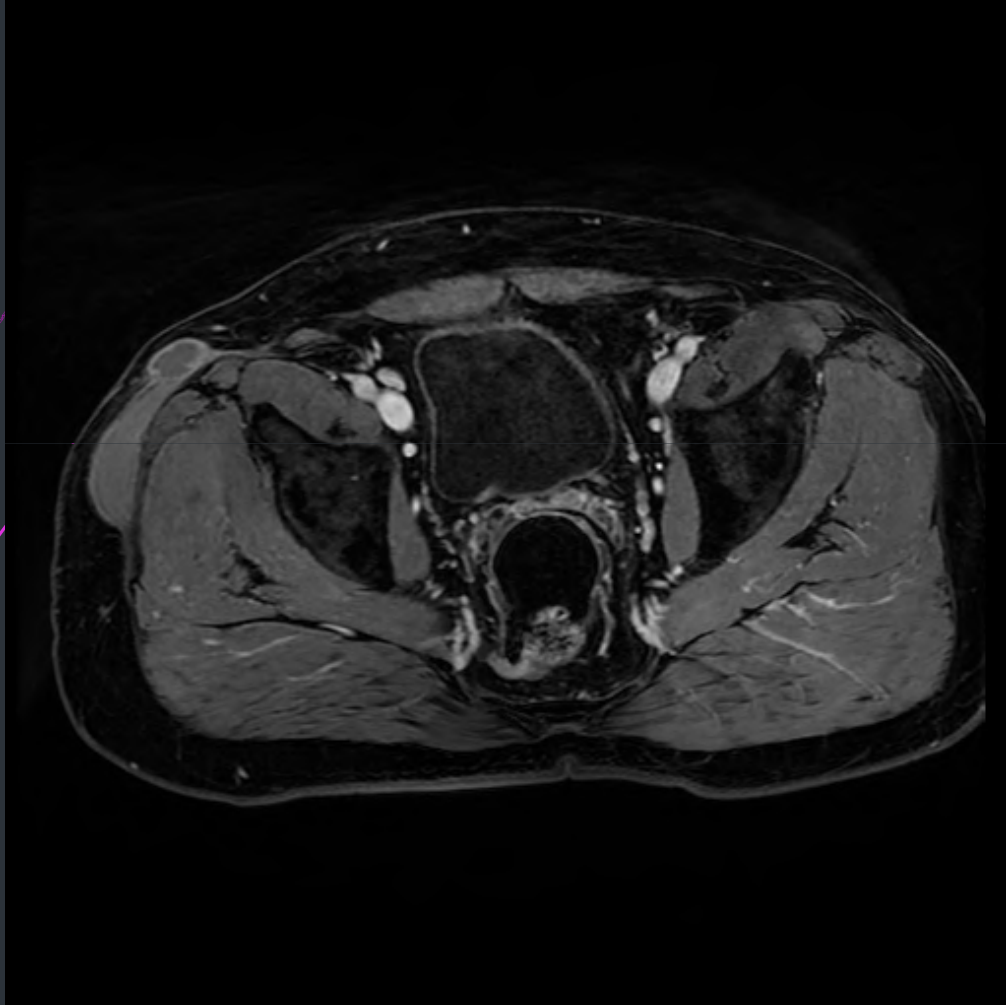

T1 gado: octubre 2020





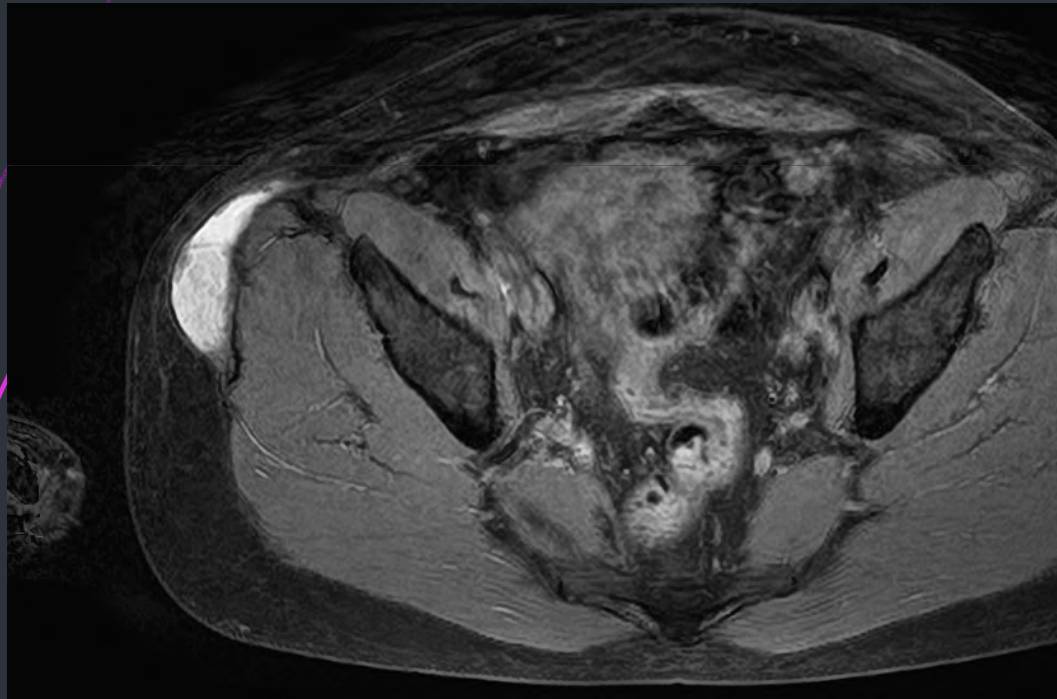

Cas 3

- A: Liposarcome
- B: Abscès
- C: Sarcoïde
- D: Bursite
- E: Morel Lavallée



Cas 3

- A: Liposarcome
- B: Abscès
- C: Sarcoïde
- D: Bursite
- E: Morel Lavallée