

Cas 4

- Homme de 63 ans
- Adressé par orthopédiste pour visco supplémentation
- Gonalgie gauche mécanique ancienne

Aspect clinique

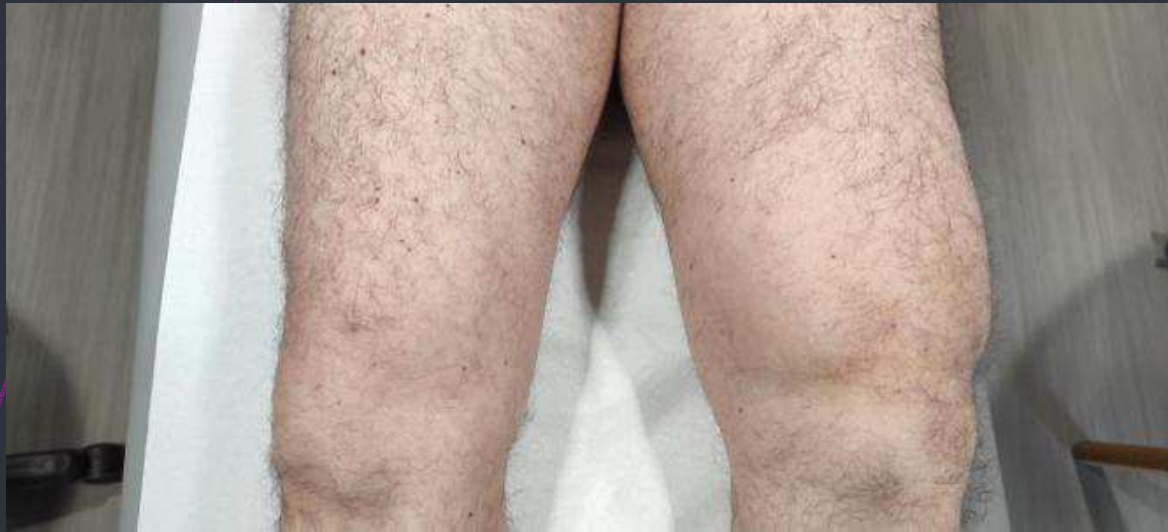

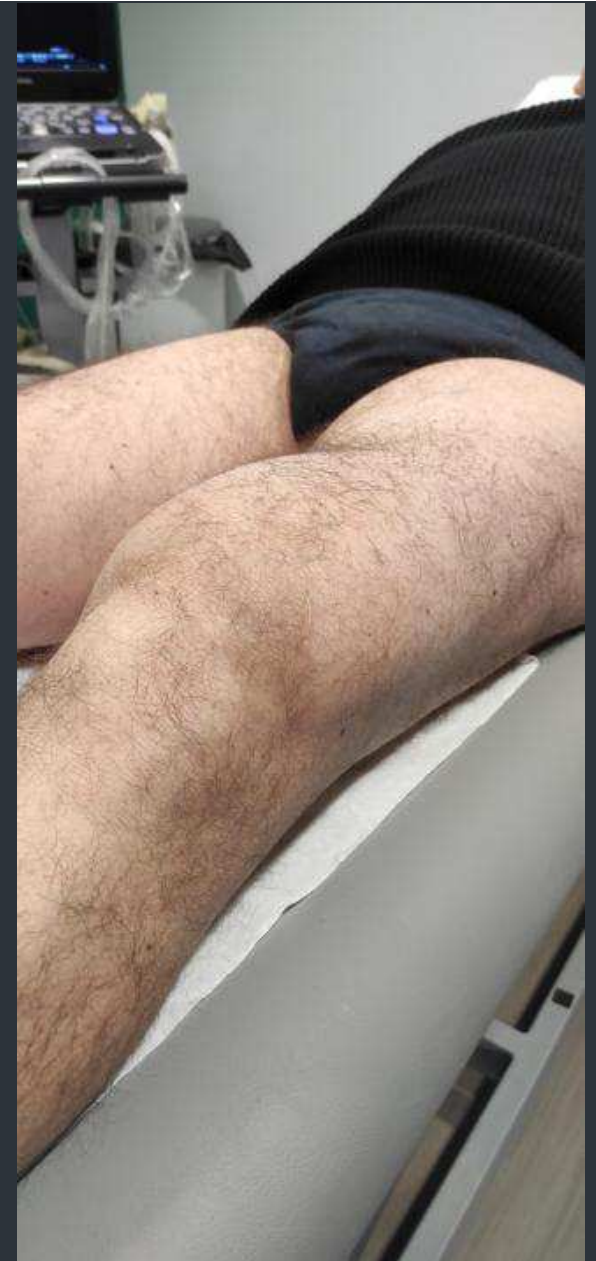

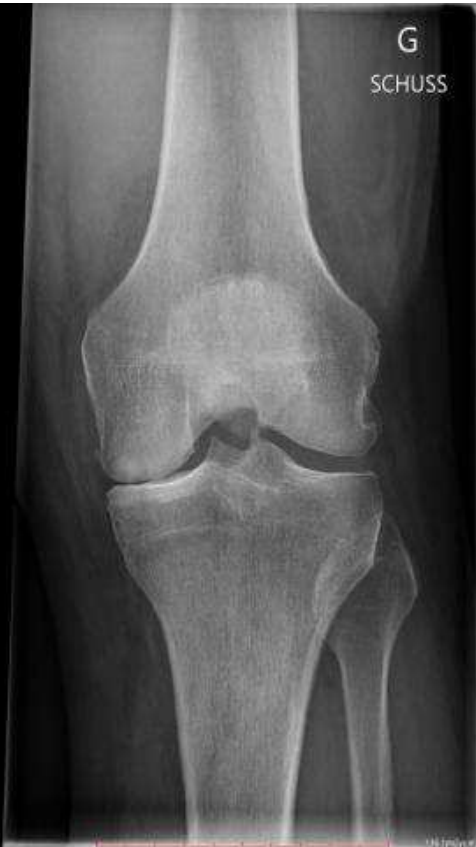

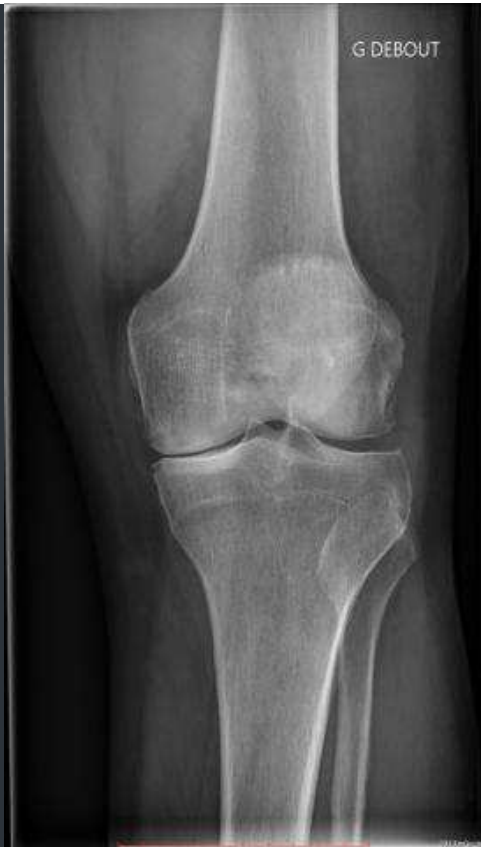

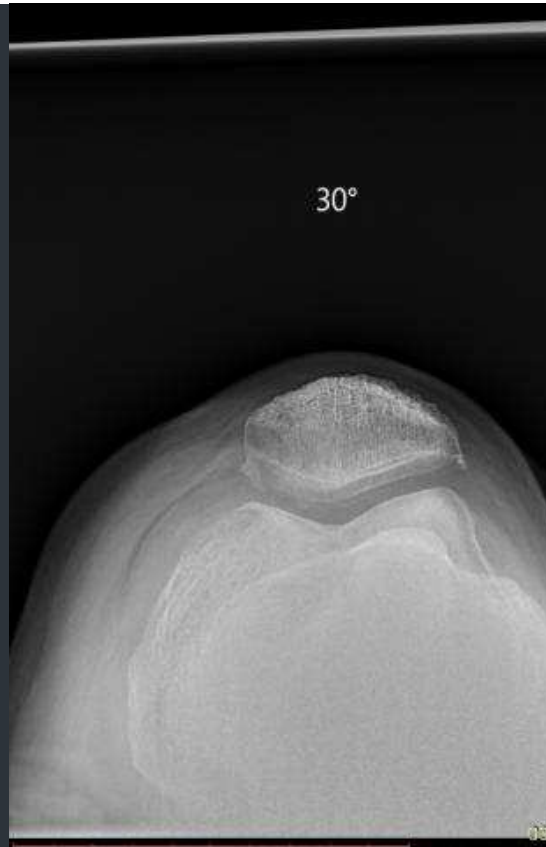

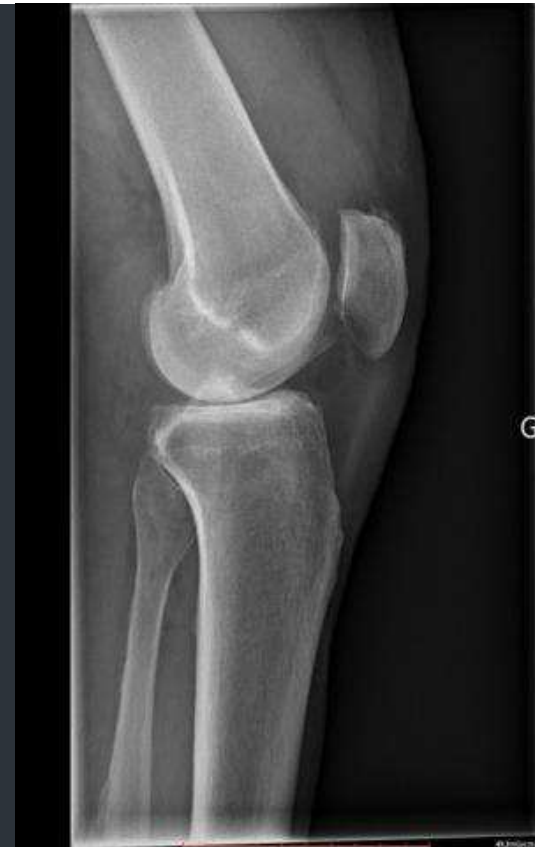

RADIOGRAPHIES



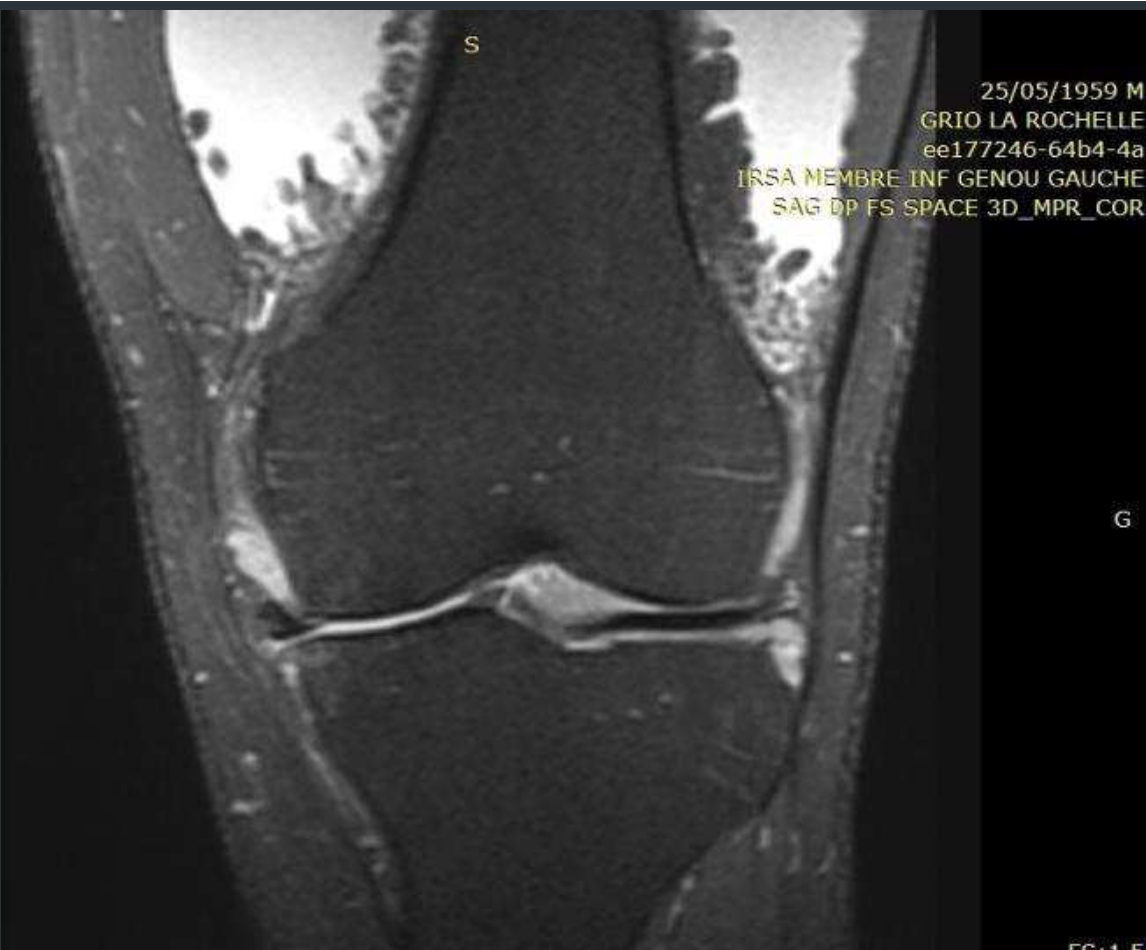

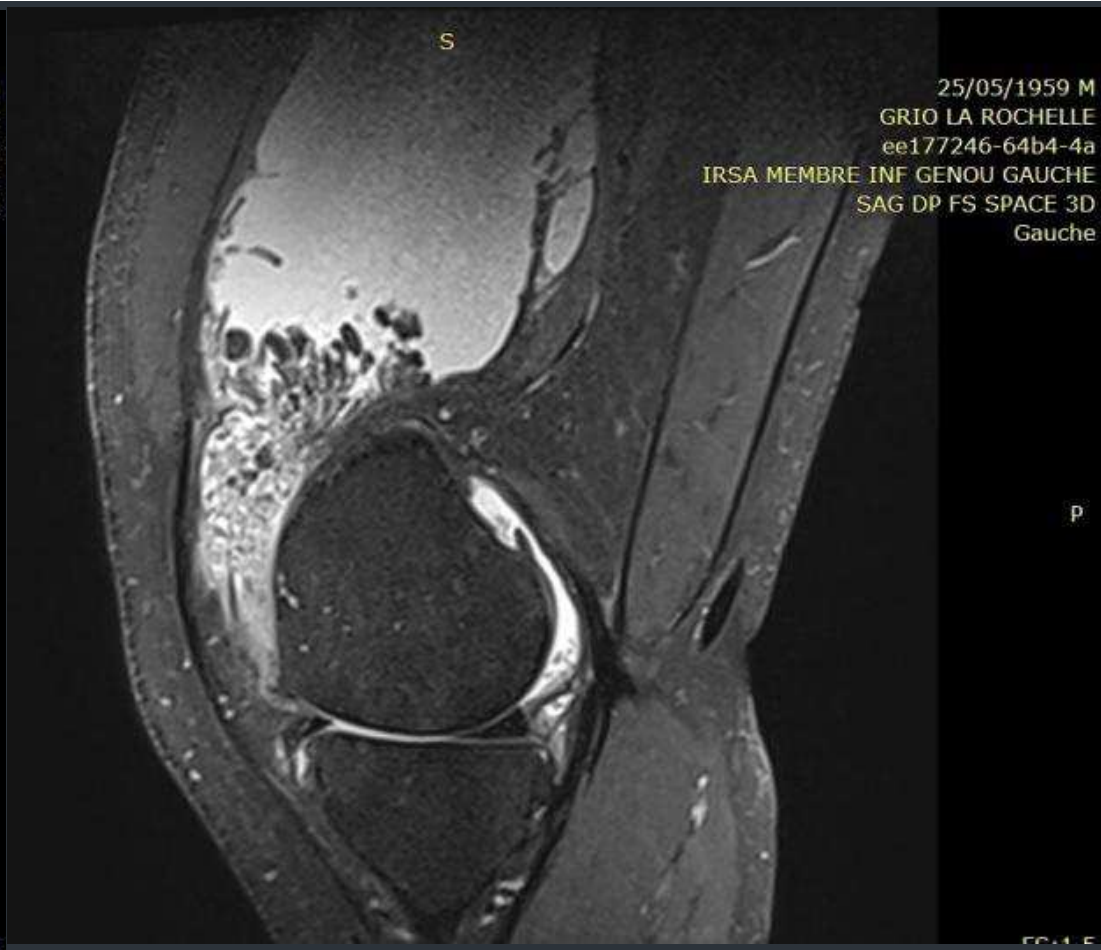

IRM







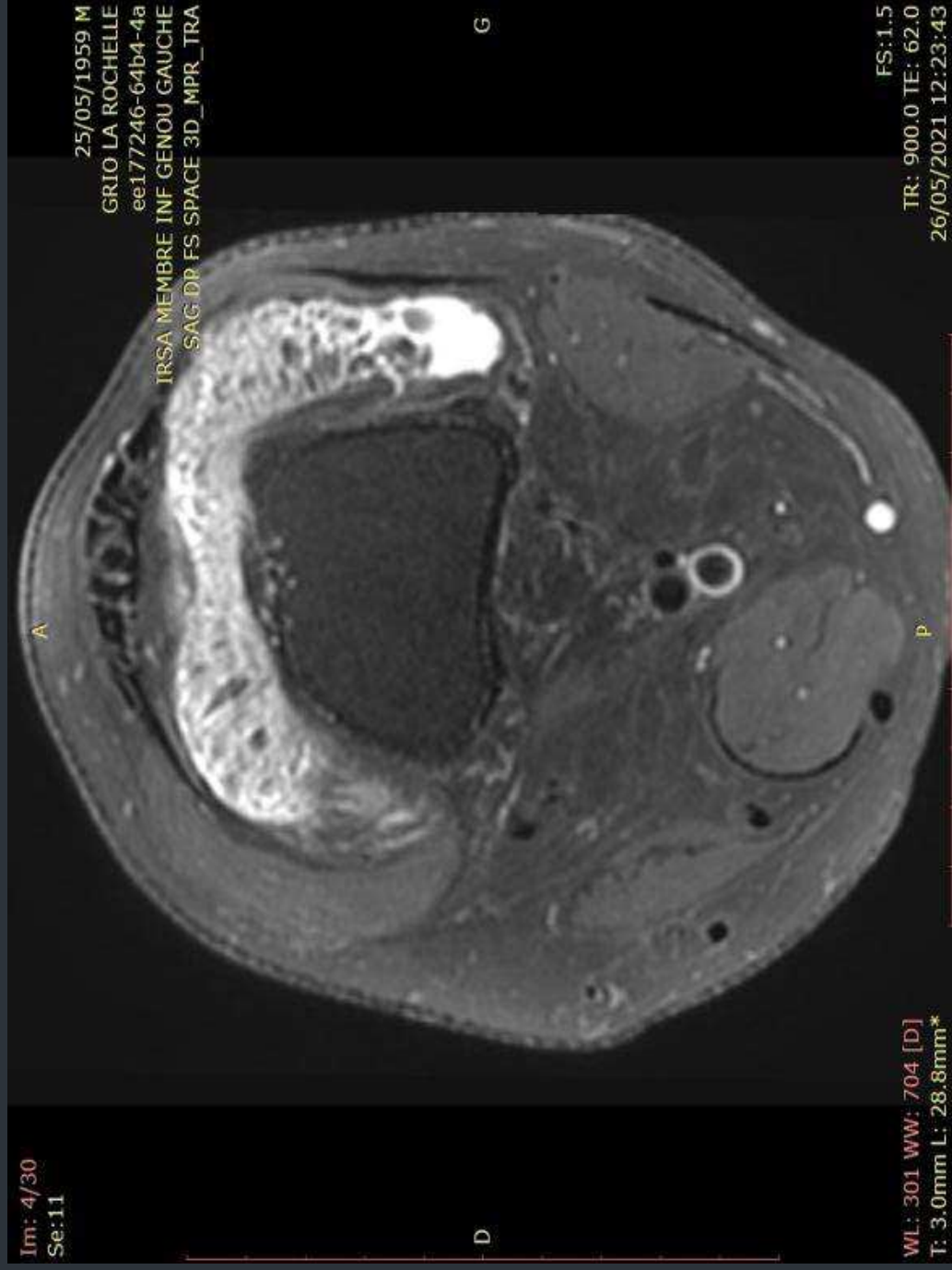

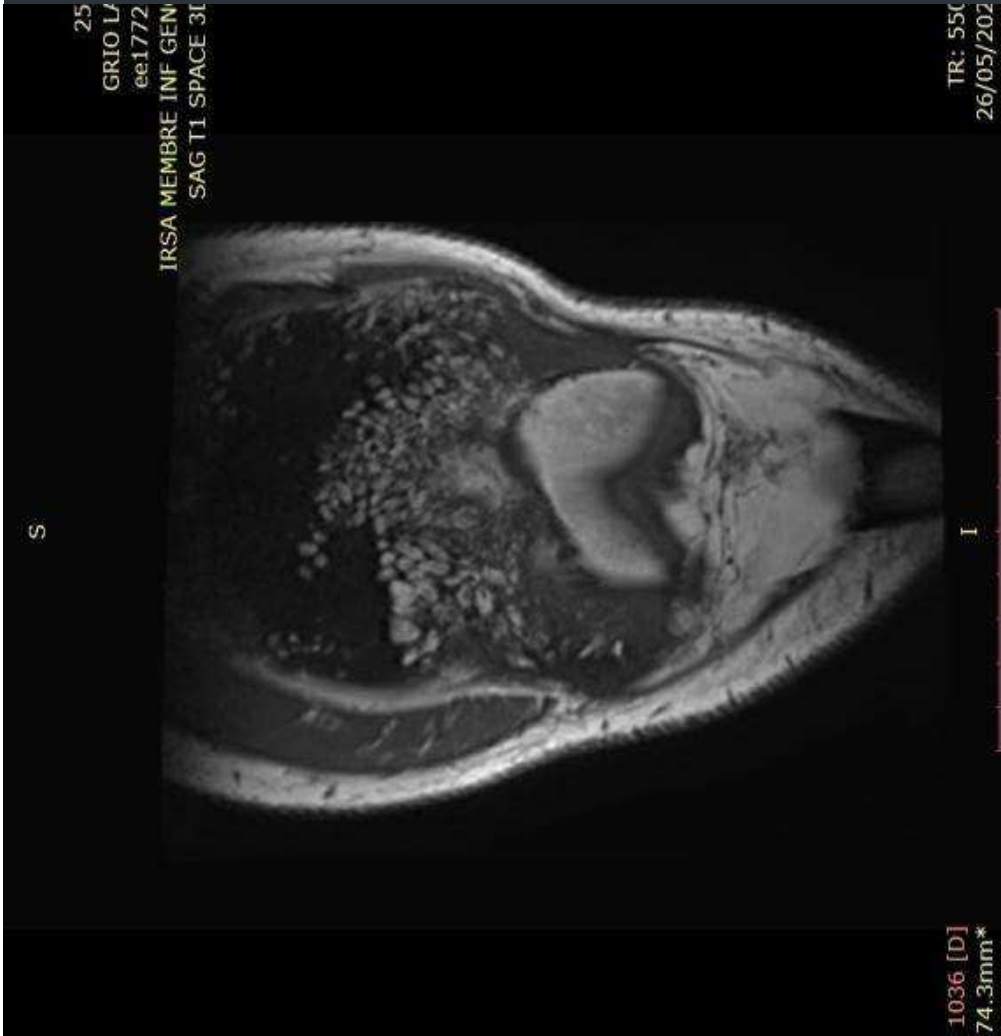

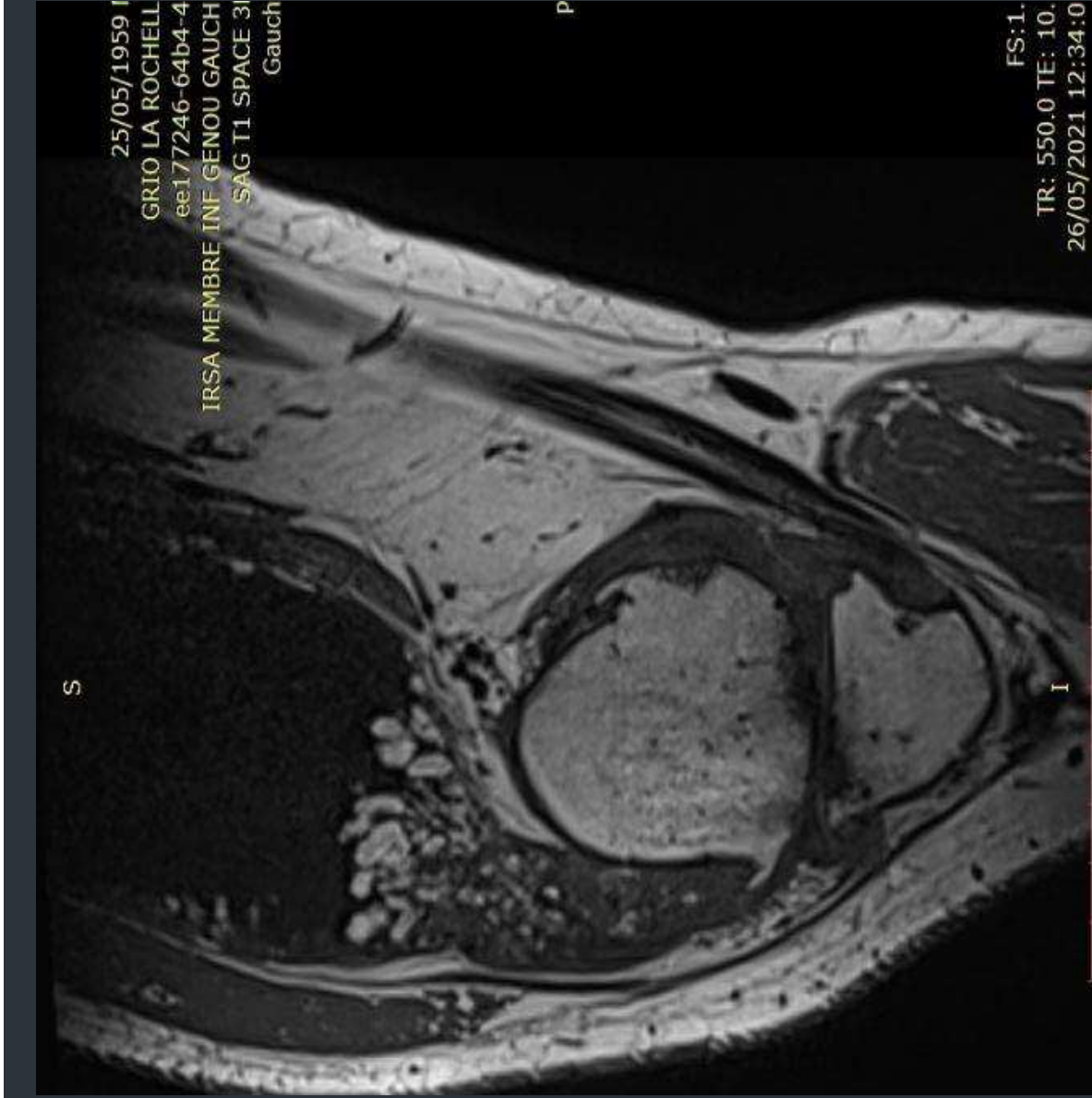

Propositions cas 4 :

- A: Chondromatose synoviale
- B: Synovialosarcome
- C: Lipome arborescent
- D: Synovite villo nodulaire
- E: Arthrite septique